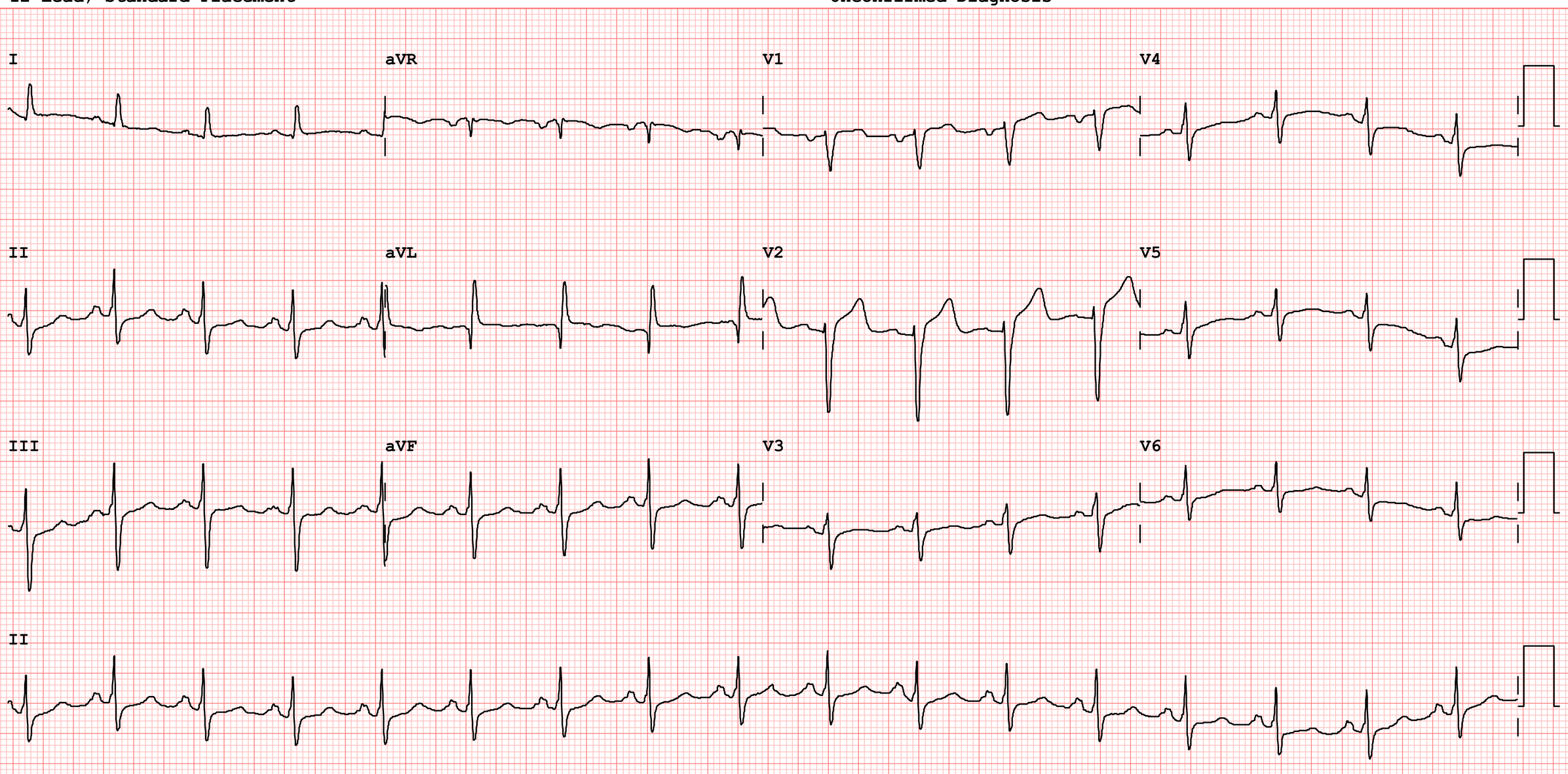
SHYAM GOKARAPU 09/06/2022 17:19:37

53 Years Male SRINIVASA HEART CENTRE,HNK,WGL.

Rate	101	. SINUS TACHYCARDIA.....rate> 99
RR	594	. VENTRICULAR PREMATURE COMPLEX.....V complex w/ short R-R interval
PR	375	. PROLONGED PR INTERVAL.....PR >205, V-rate 91-120
QRSD	111	. LEFT ATRIAL ENLARGEMENT.....P, P'>60mS, <-0.15mV V1
QT	352	. LEFT AXIS DEVIATION.....QRS axis (-30,-90)
QTcB	457	. PROBABLE ANTEROSEPTAL INFARCT, RECENT.....Q, ST>0.15mV, T neg, V1-V2
QTcF	419	. BASELINE WANDER IN LEAD(S) V3,V4,V5
--AXIS--		
P	72	
QRS	-34	
T	73	

- ABNORMAL ECG -

12 Lead; Standard Placement Unconfirmed Diagnosis



Device: Speed: 25 mm/sec Limb: 10 mm/mV Chest: 10.0 mm/mV F 60~ 0.15-150 Hz 100B CL P?